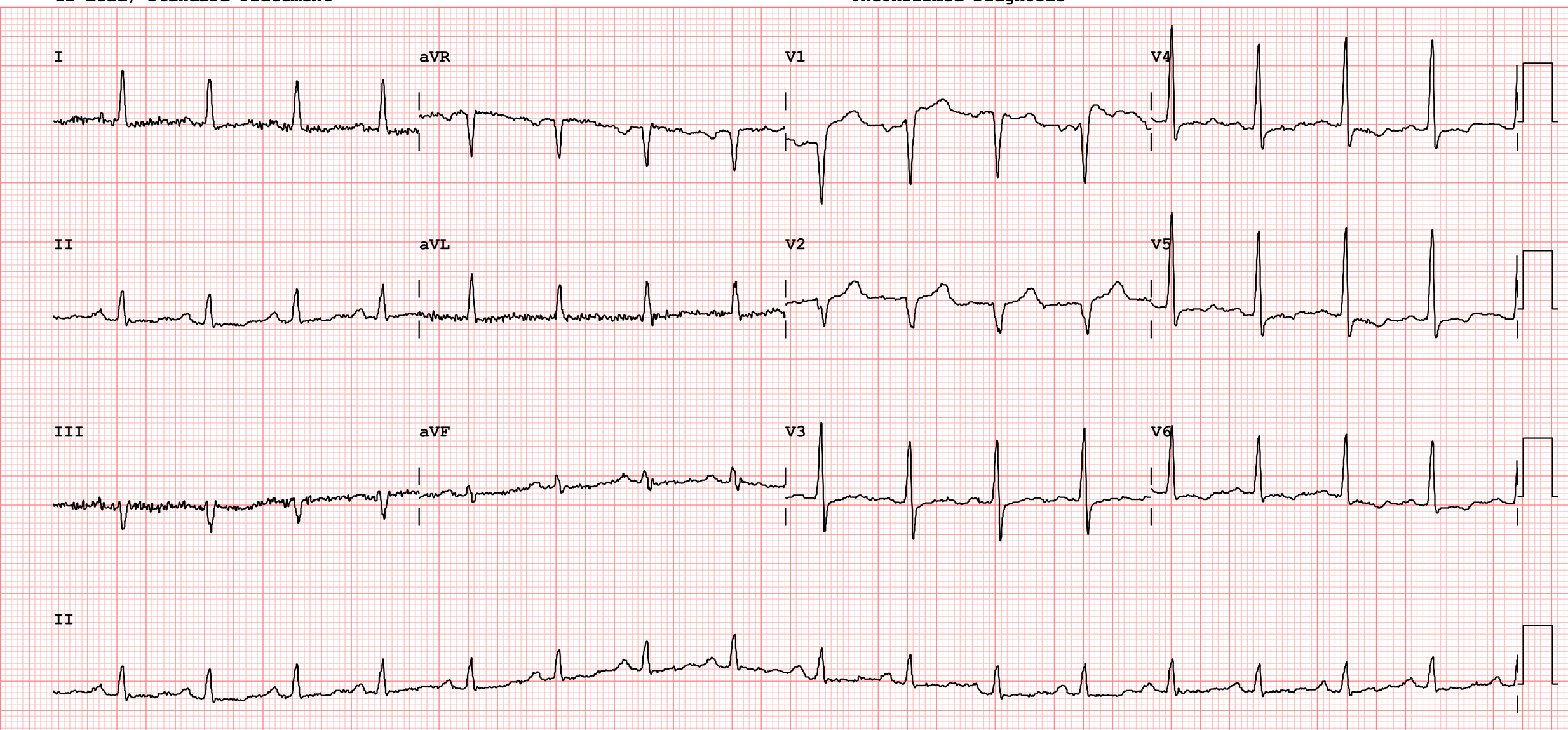
PONUGOTI ASHOKRAO 28/02/2021 10:51:20

65 Years Male SRINIVASA HEART CENTRE,HNK,WGL.

Rate	101	. SINUS TACHYCARDIA.....rate> 99
RR	594	. PROBABLE LEFT ATRIAL ENLARGEMENT.....P >50mS, <-0.10mV V1
PR	171	. BORDERLINE REPOLARIZATION ABNORMALITY.....ST dep & abnormal T
QRSD	104	. BASELINE WANDER IN LEAD(S) V1,V2
QT	332	
QTcB	431	
QTcF	395	
--AXIS--		
P	65	
QRS	11	
T		

- BORDERLINE ECG -

12 Lead; Standard Placement Unconfirmed Diagnosis



Device: Speed: 25 mm/sec Limb: 10 mm/mV Chest: 10.0 mm/mV F 60~ 0.15-150 Hz 100B CL P?